

Equine Digital Venogram

Radiographs Zeus dated 11/30/15:



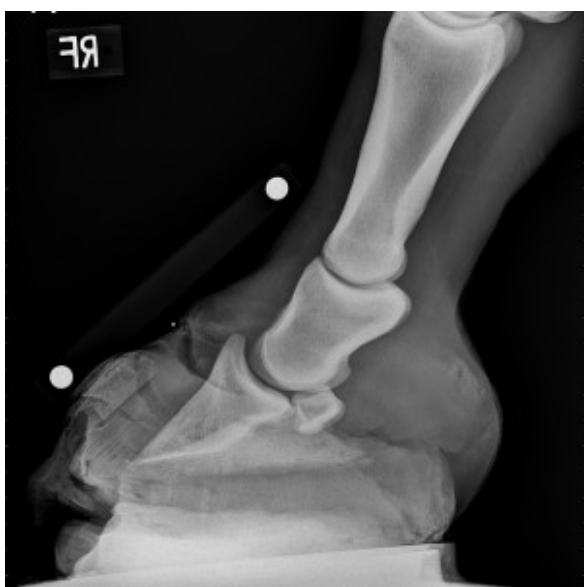

RF-lat



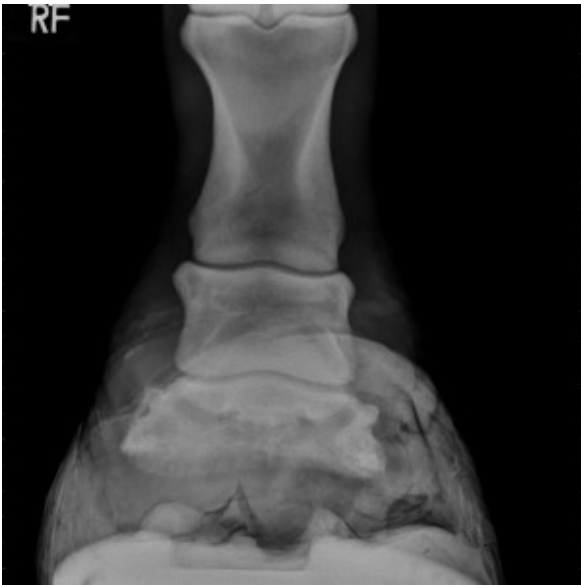

RF-DP



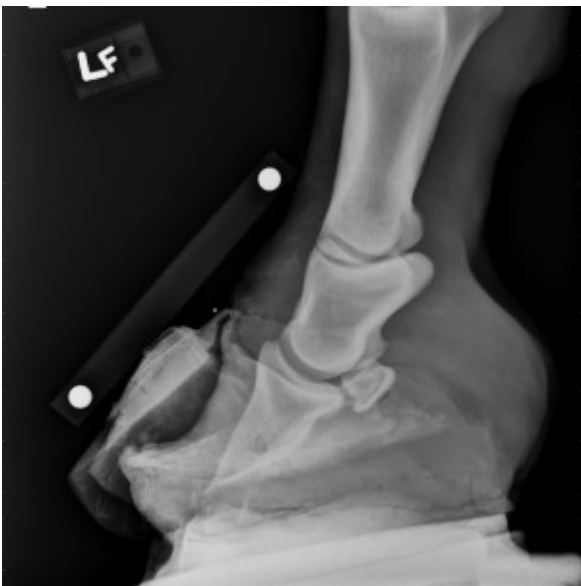

LF-lat



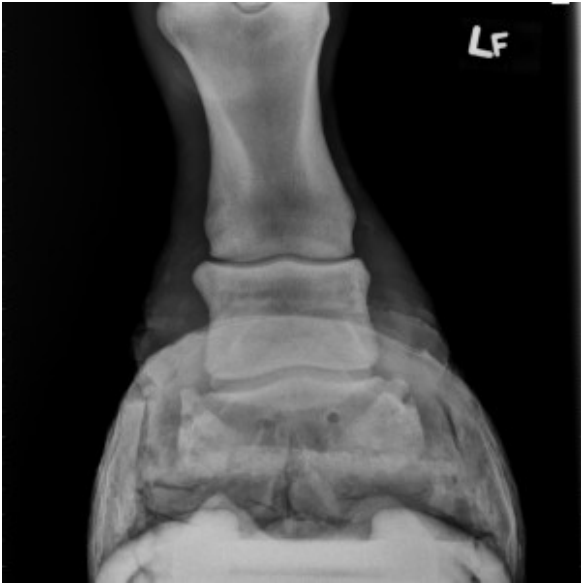

LF-DP

Radiographs Zeus dated 03/02/16:



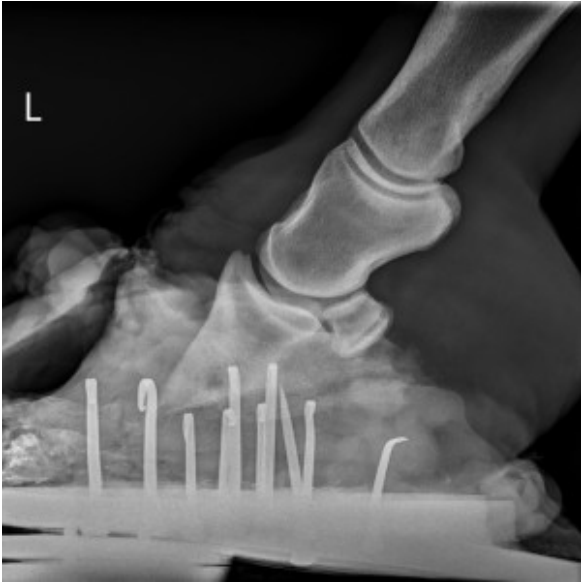

Left



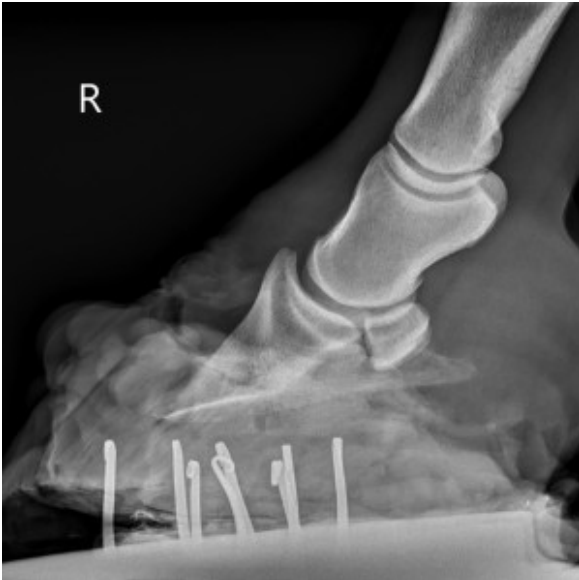

Right

Further information:

The use of digital venography for assesment of perfusion deficits in chronic laminitis (PDF-file)

How to perform the Digital Venogram (PDF-file)

http://www.nanric.com/perform_venogram.html